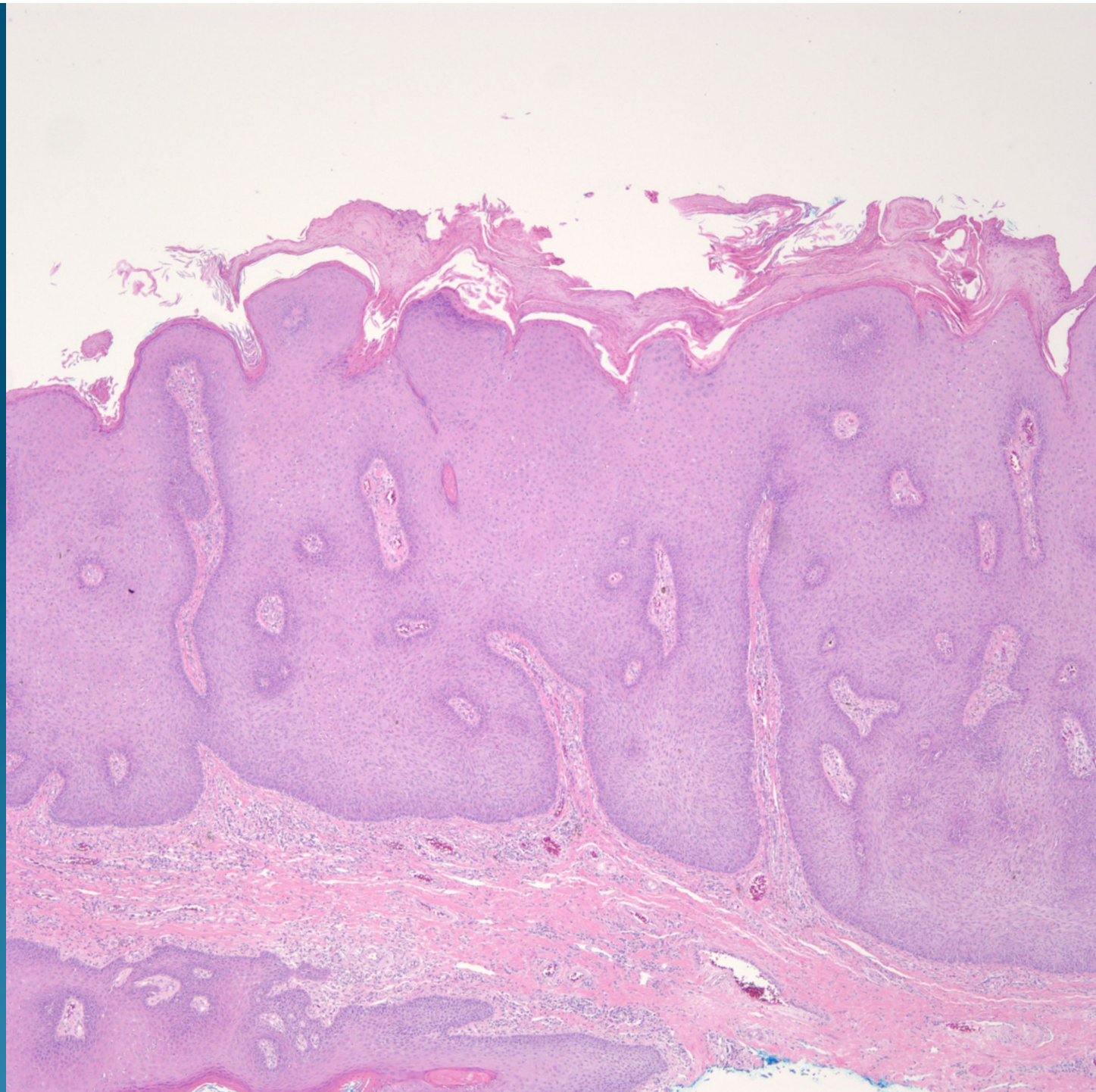
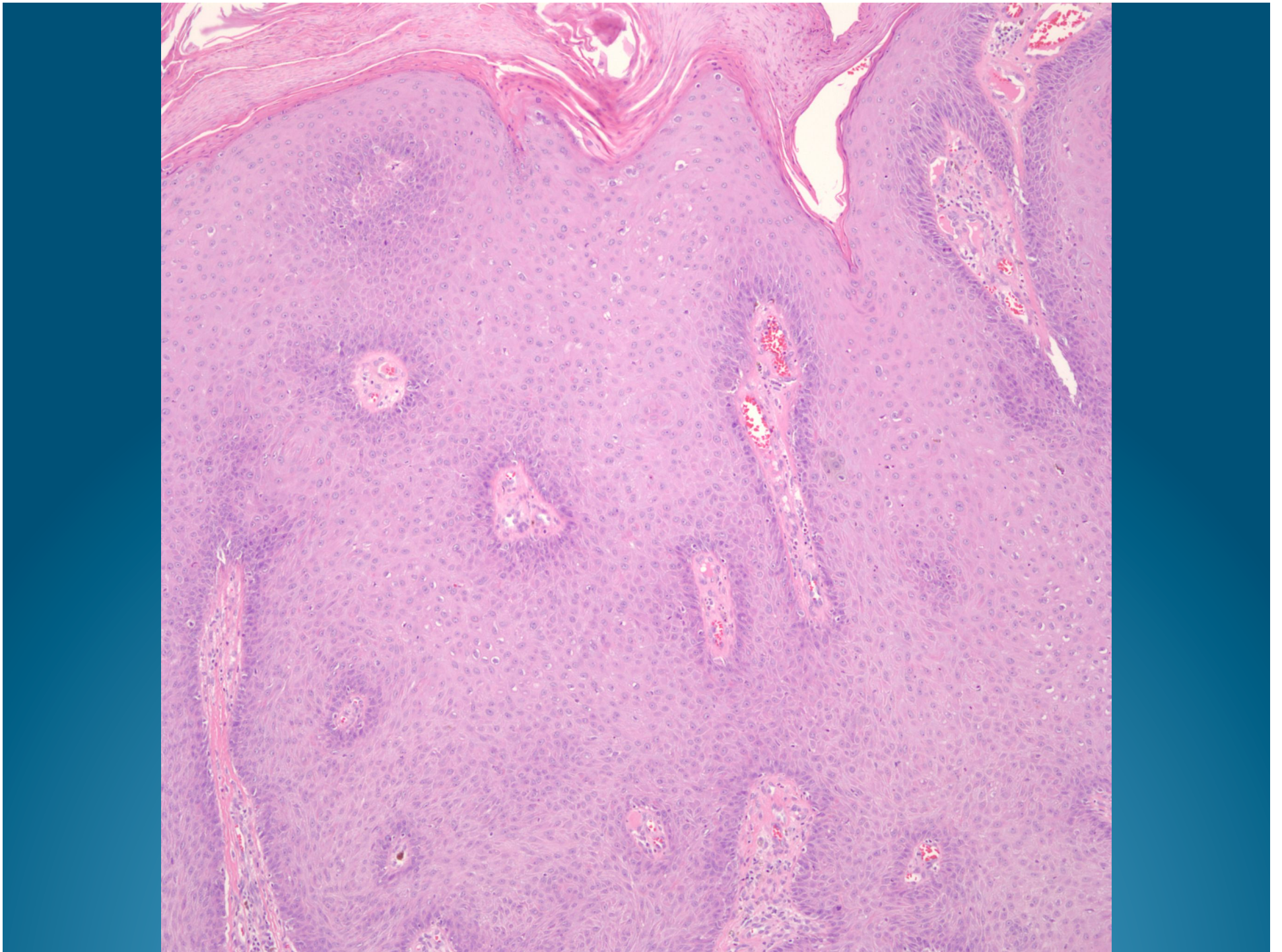
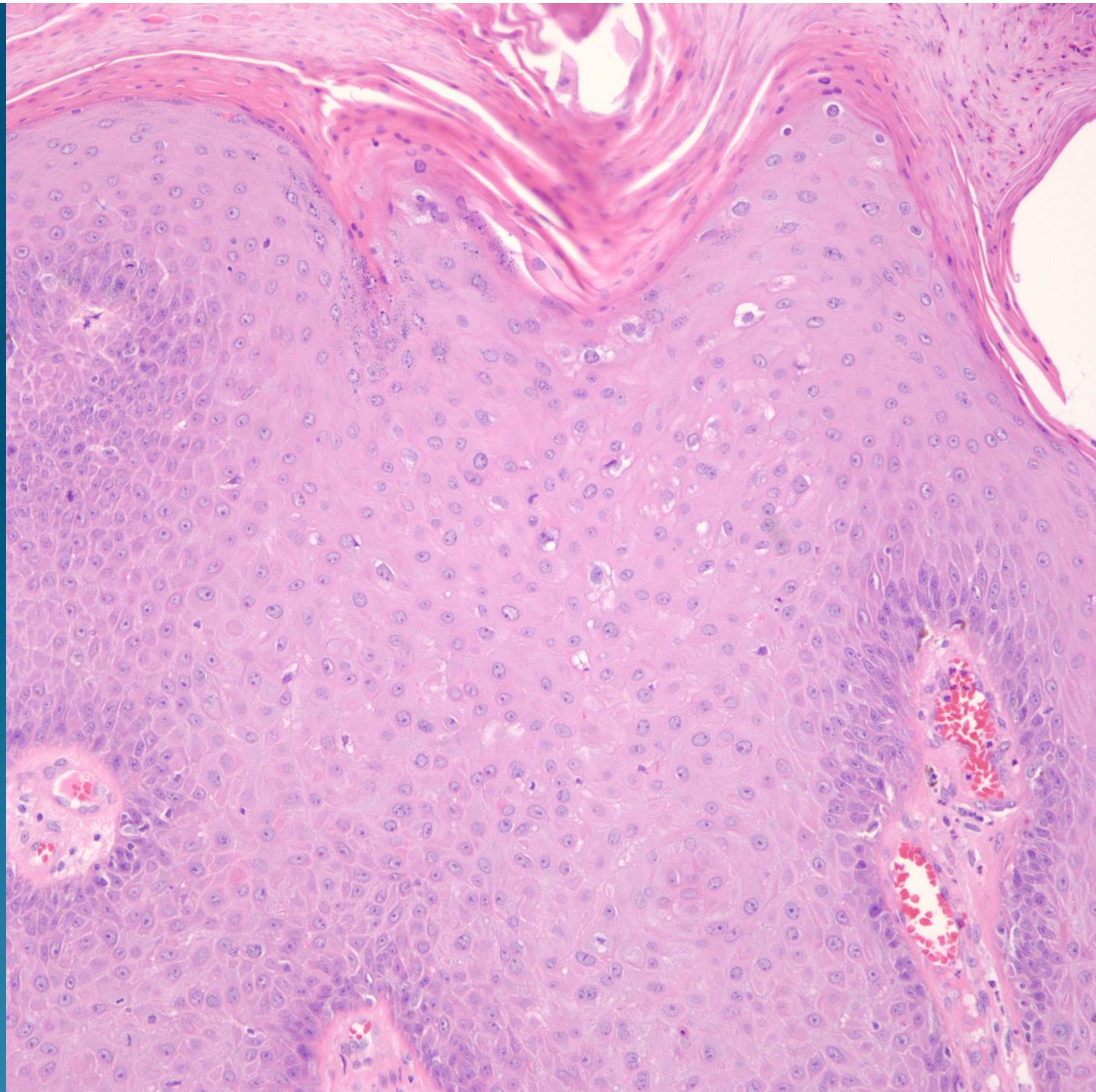
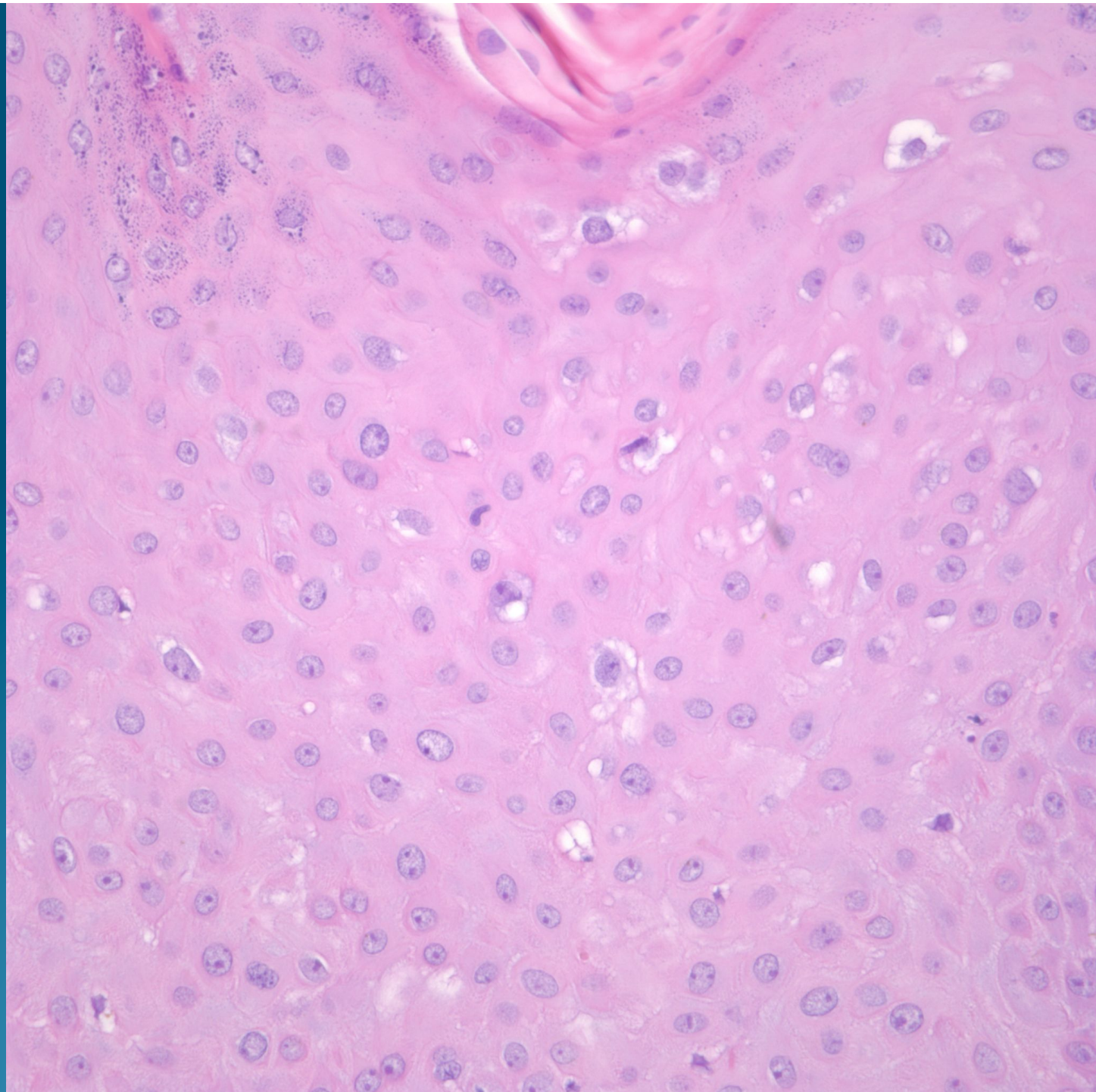




Condyloma acuminatum

Pearls



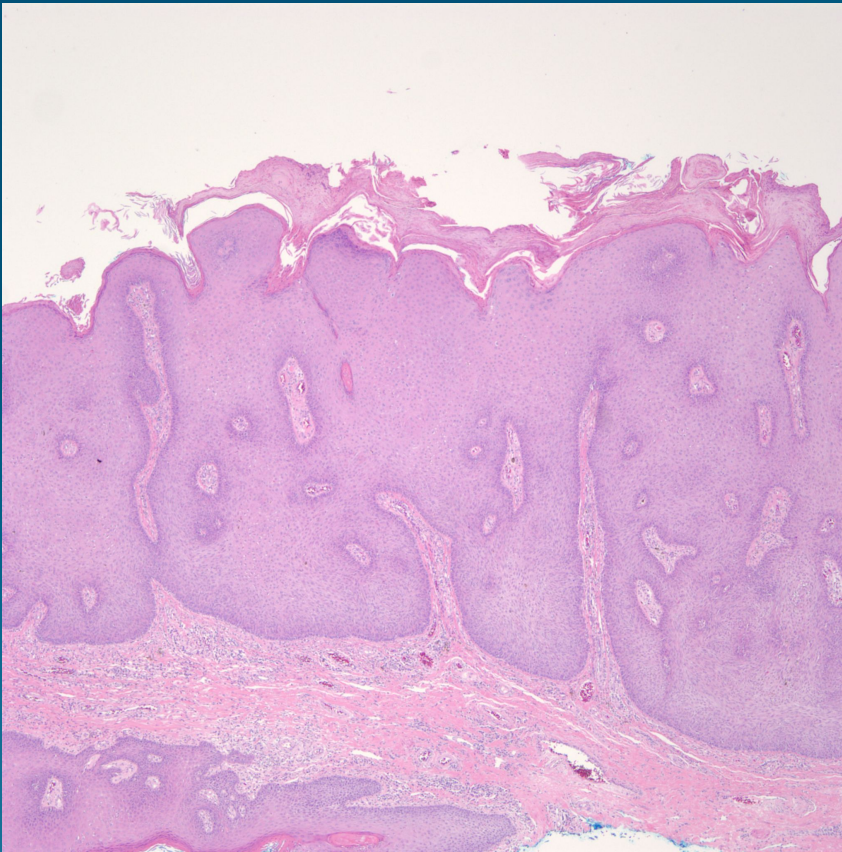

- Gently mammillated architecture with rounded rete ridges
- Superficial koilocytes
- Minimal atypia
- Clinical-pathological correlation